extended transcaruncular approach

insertion of the medial canthal tendon

anterior limb
posterior limb



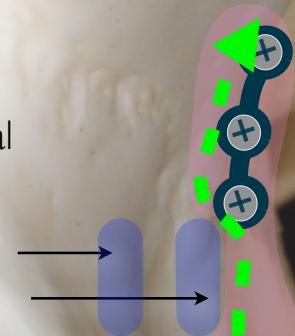

extended transconjunctival approach

insertion of the posterior limb of the lateral canthal tendon



transconjunctival approach

Ambrus Wille